ACADEMIE INTERNATIONALE DE PATHOLOGIE DIVISION FRANÇAISE

Cancers gastriques (sporadic and familial) et états précancéreux

Cas 2

Fátima Carneiro
IPATIMUP & FMUP/HSJ
Porto, Portugal

Case 2 - H06/11264 - Male, 31 y, fungating gastric neoplasia



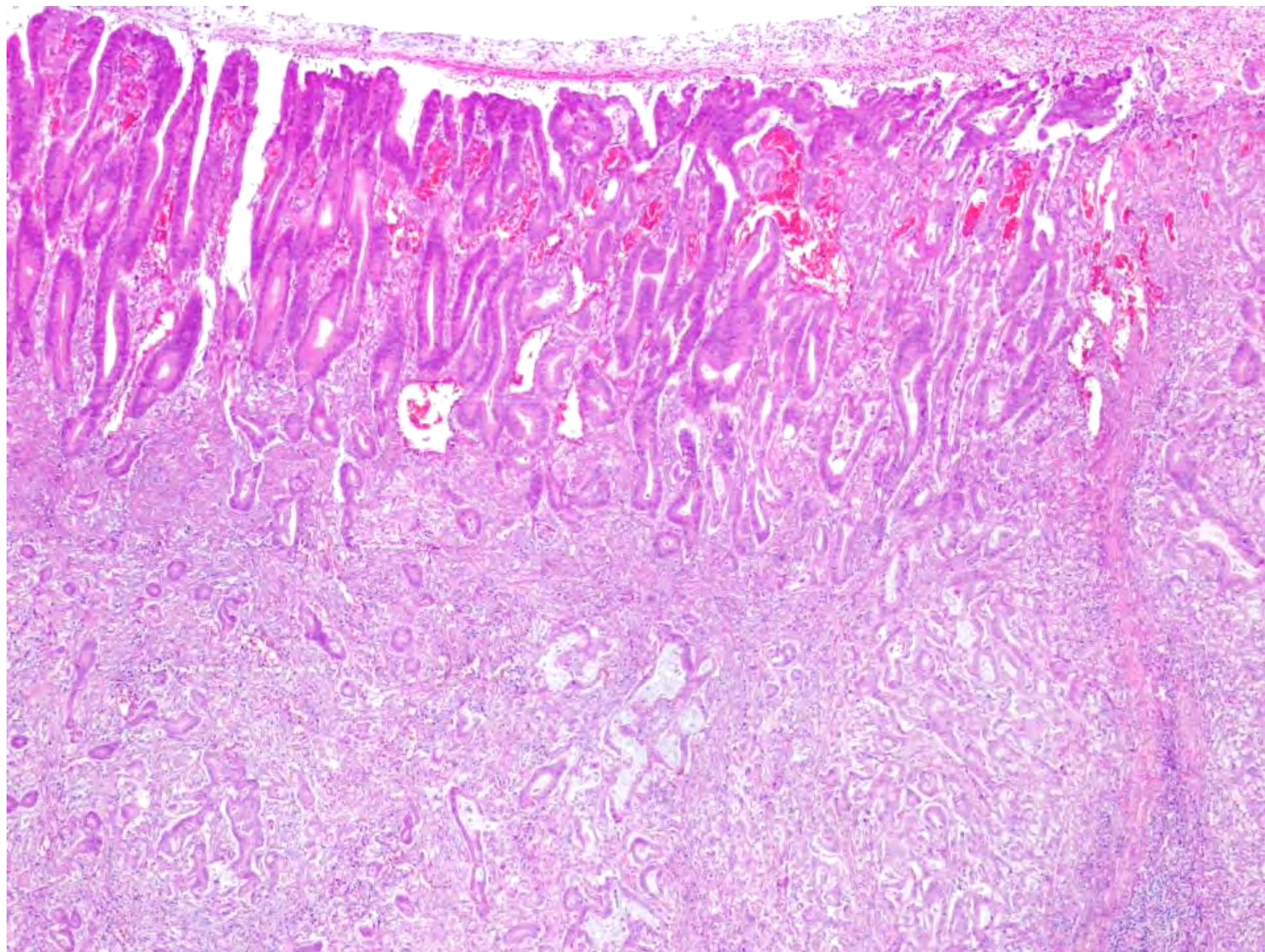

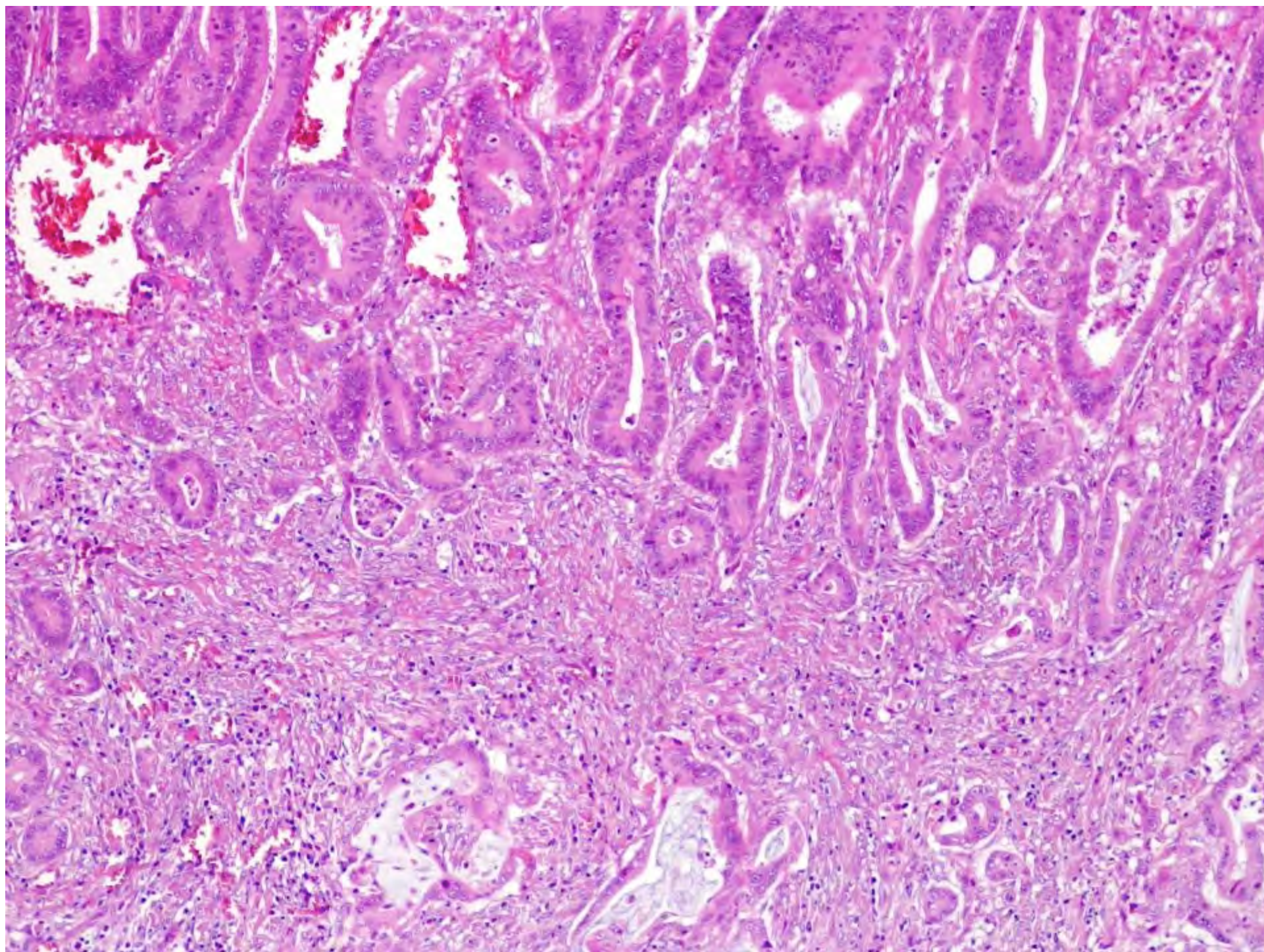

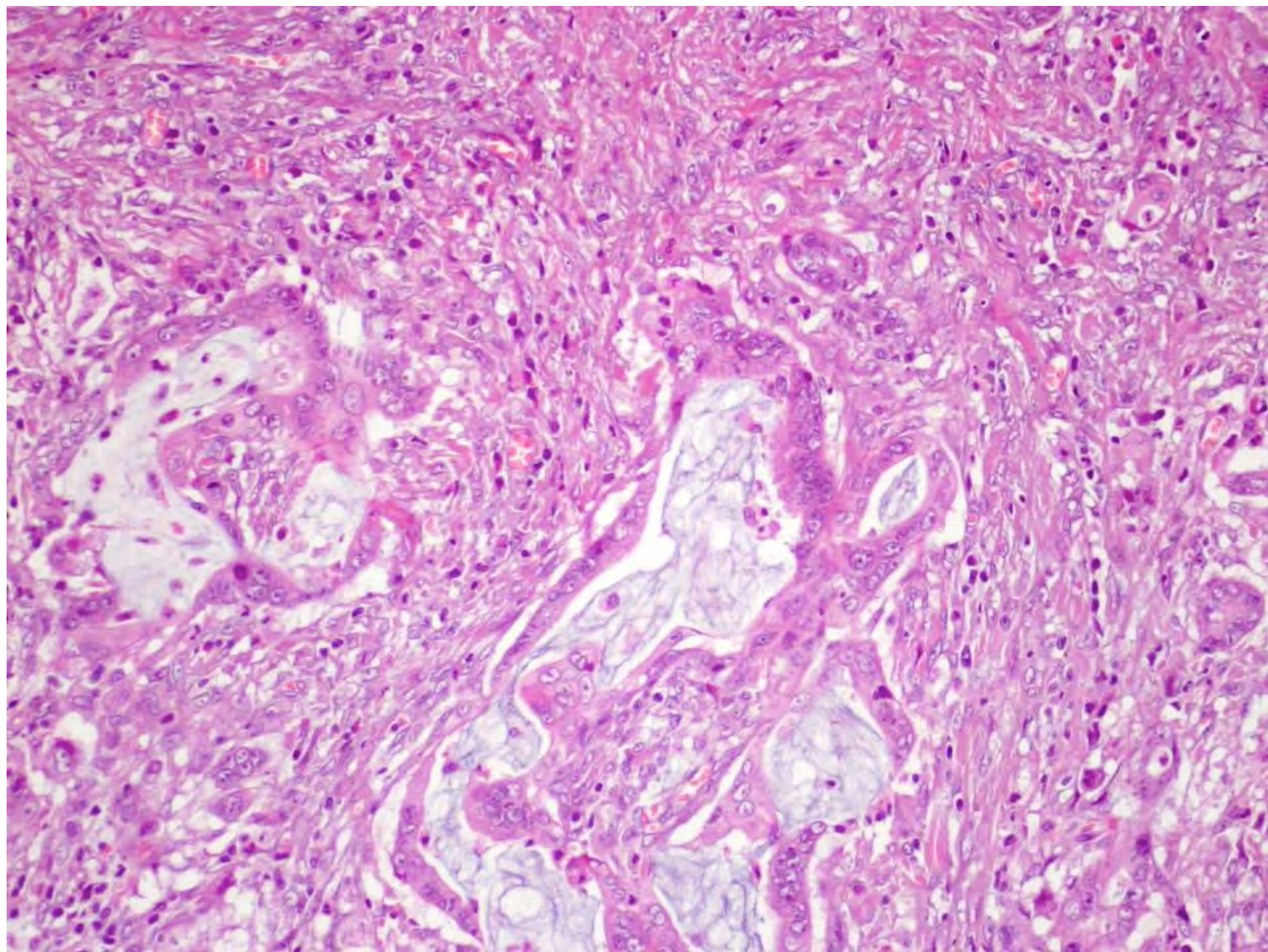

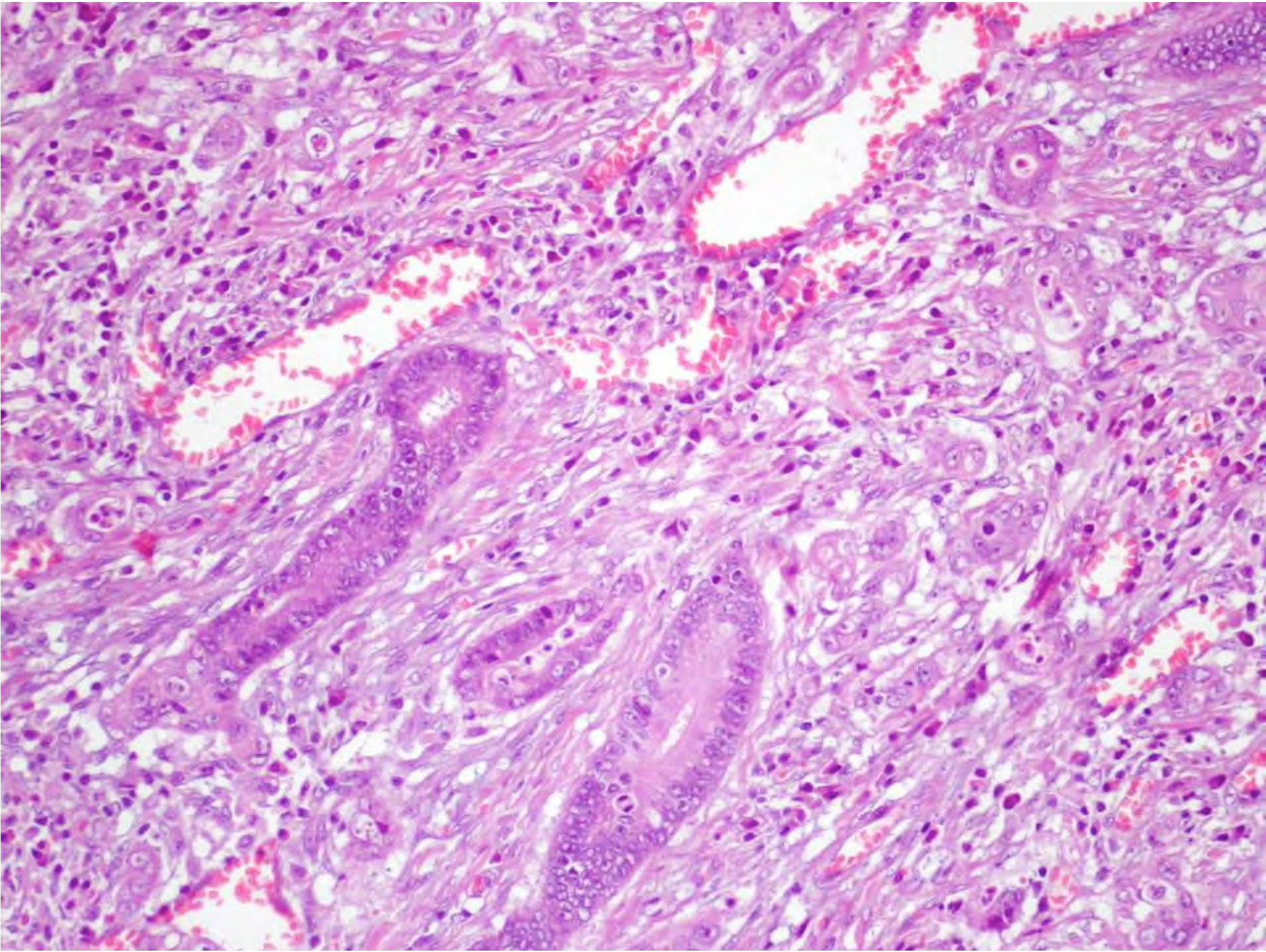

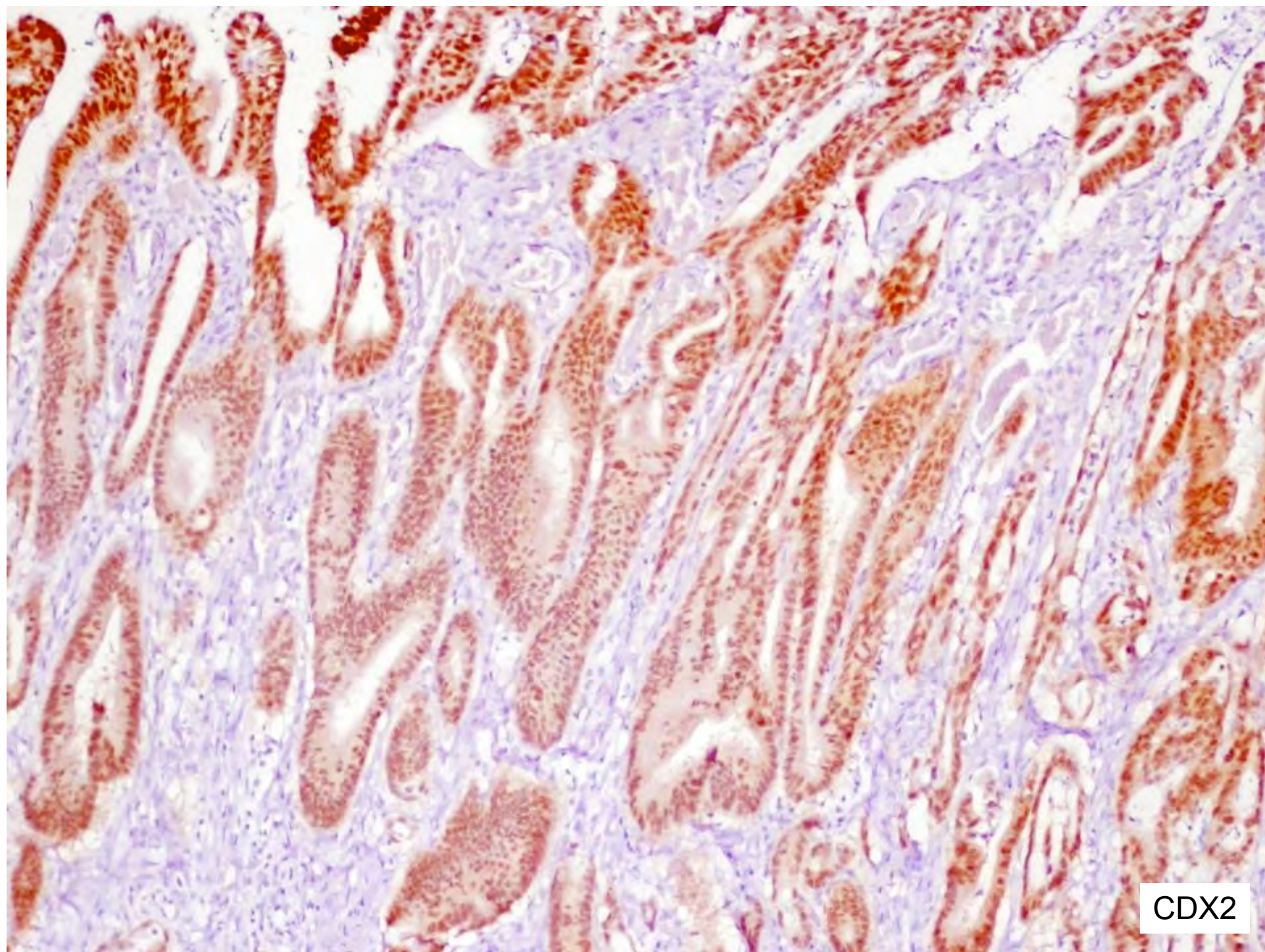

CDX2



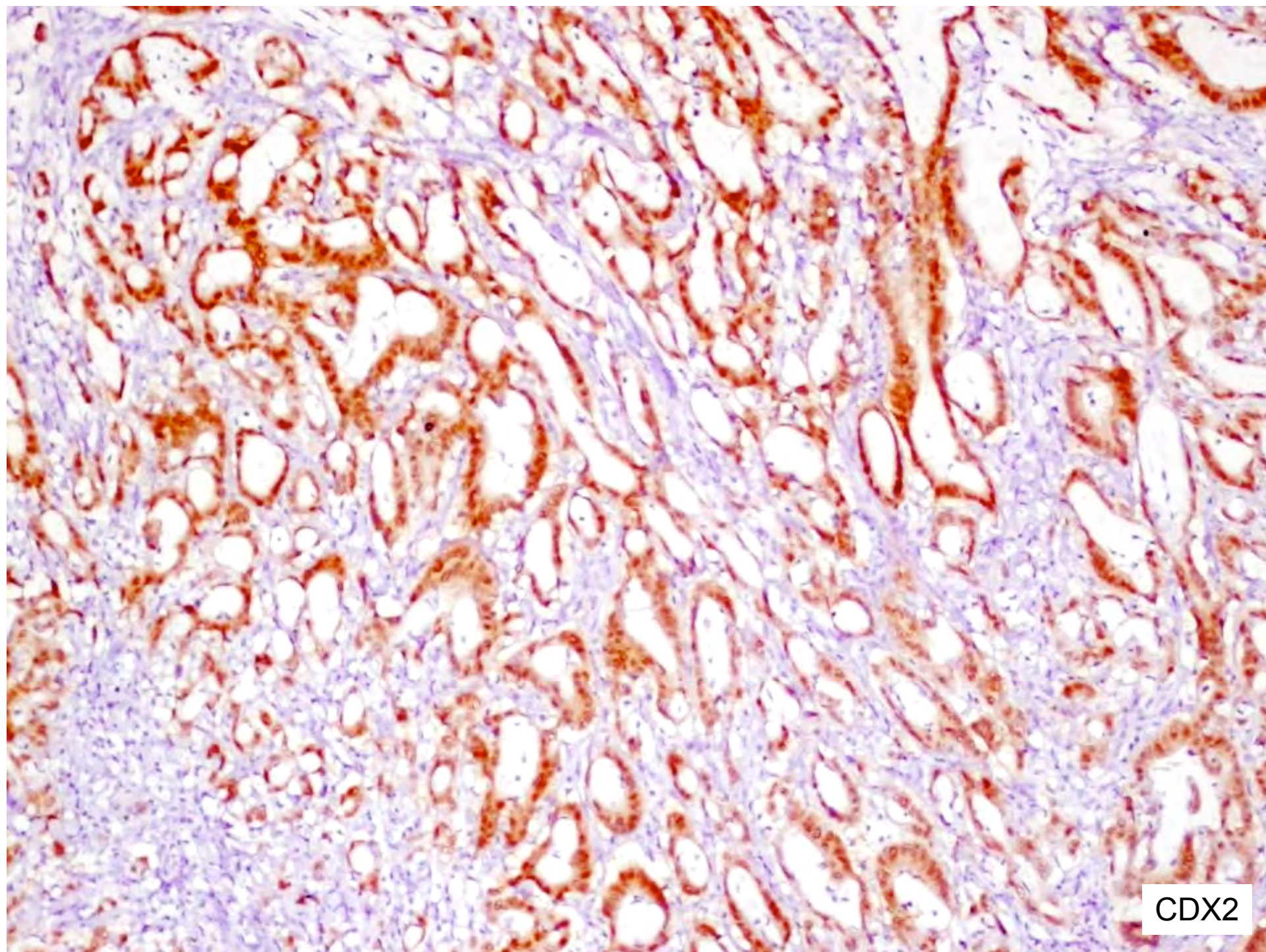

CDX2



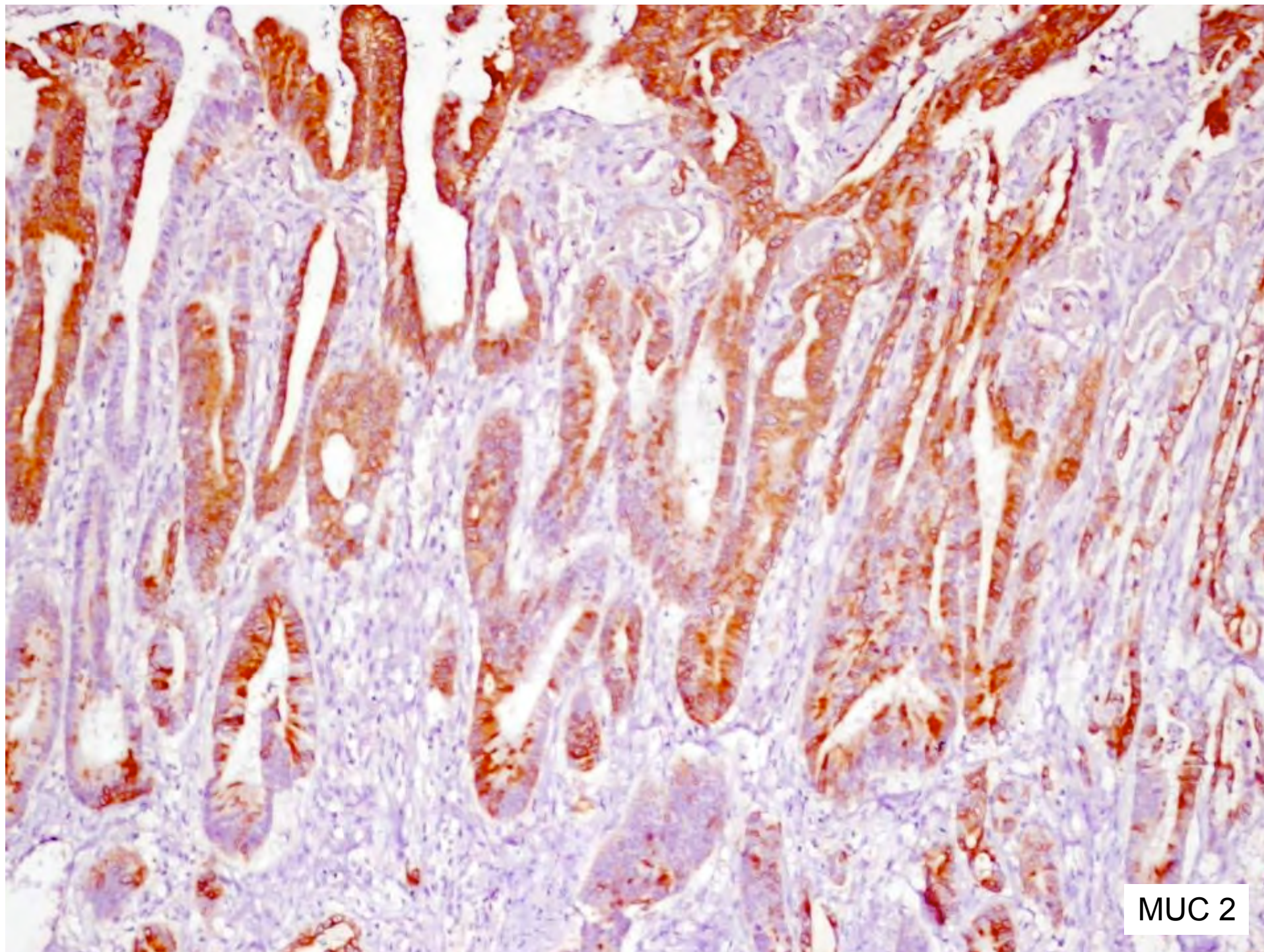

MUC 2



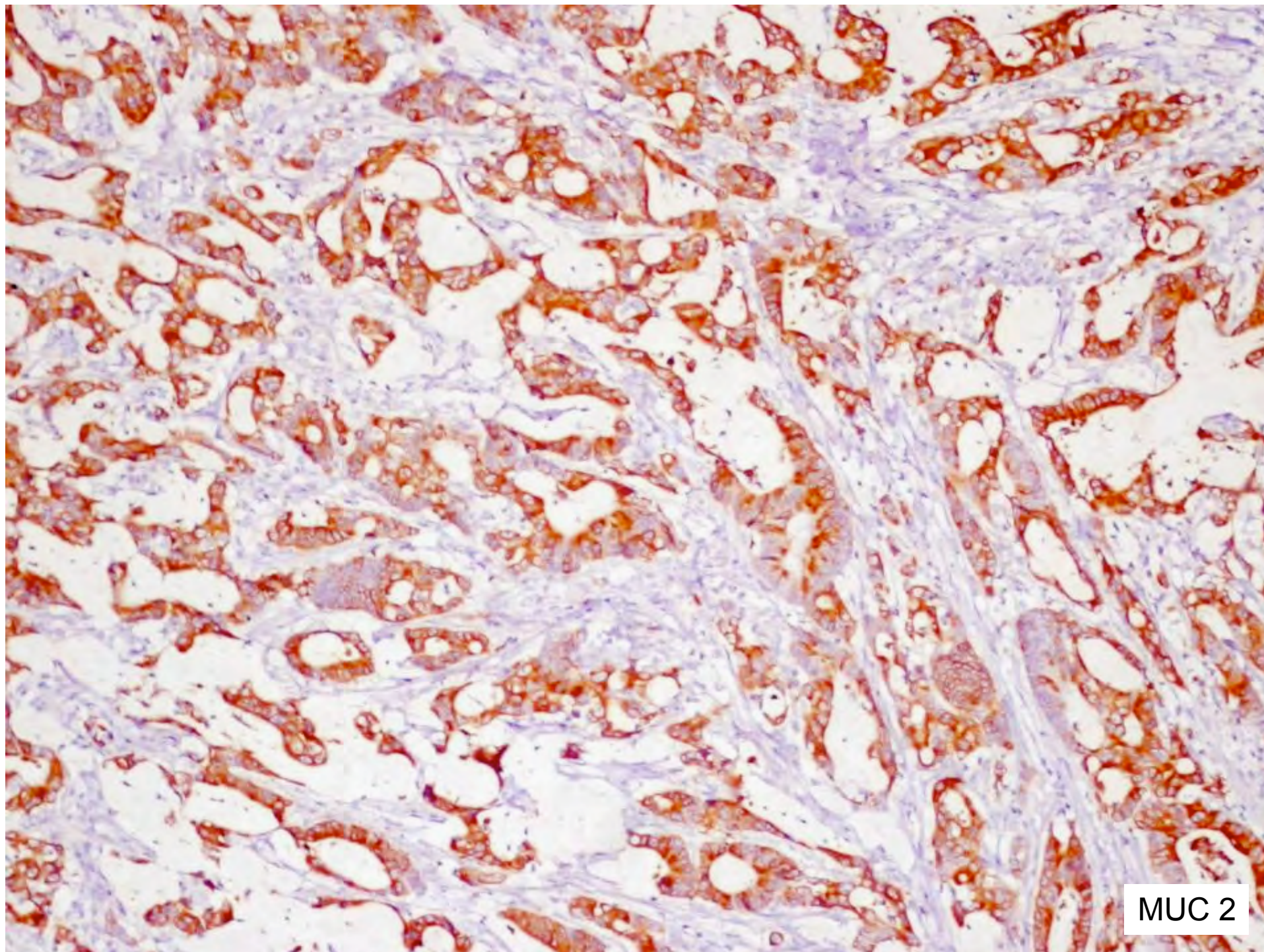

MUC 2



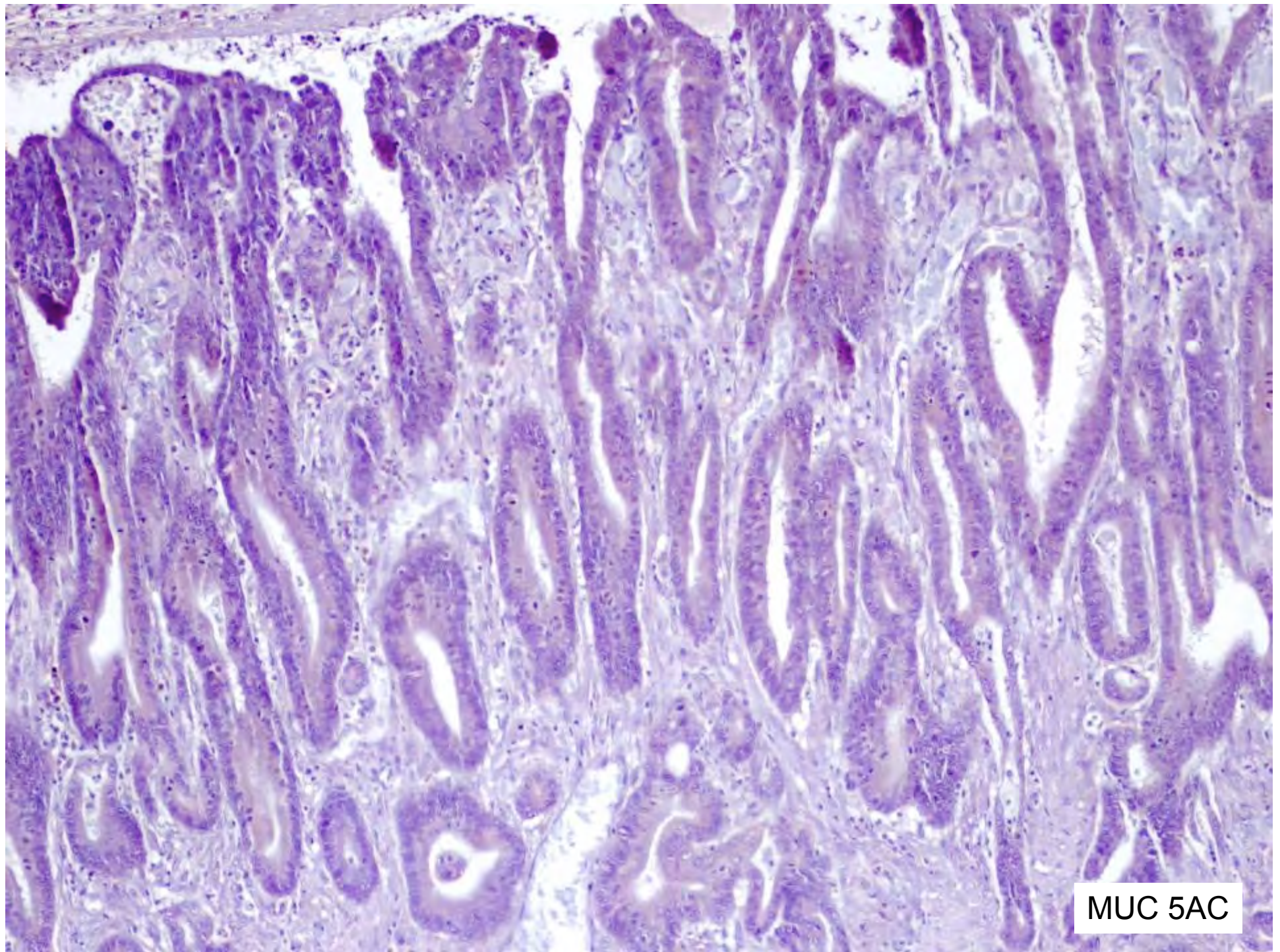

MUC 5AC



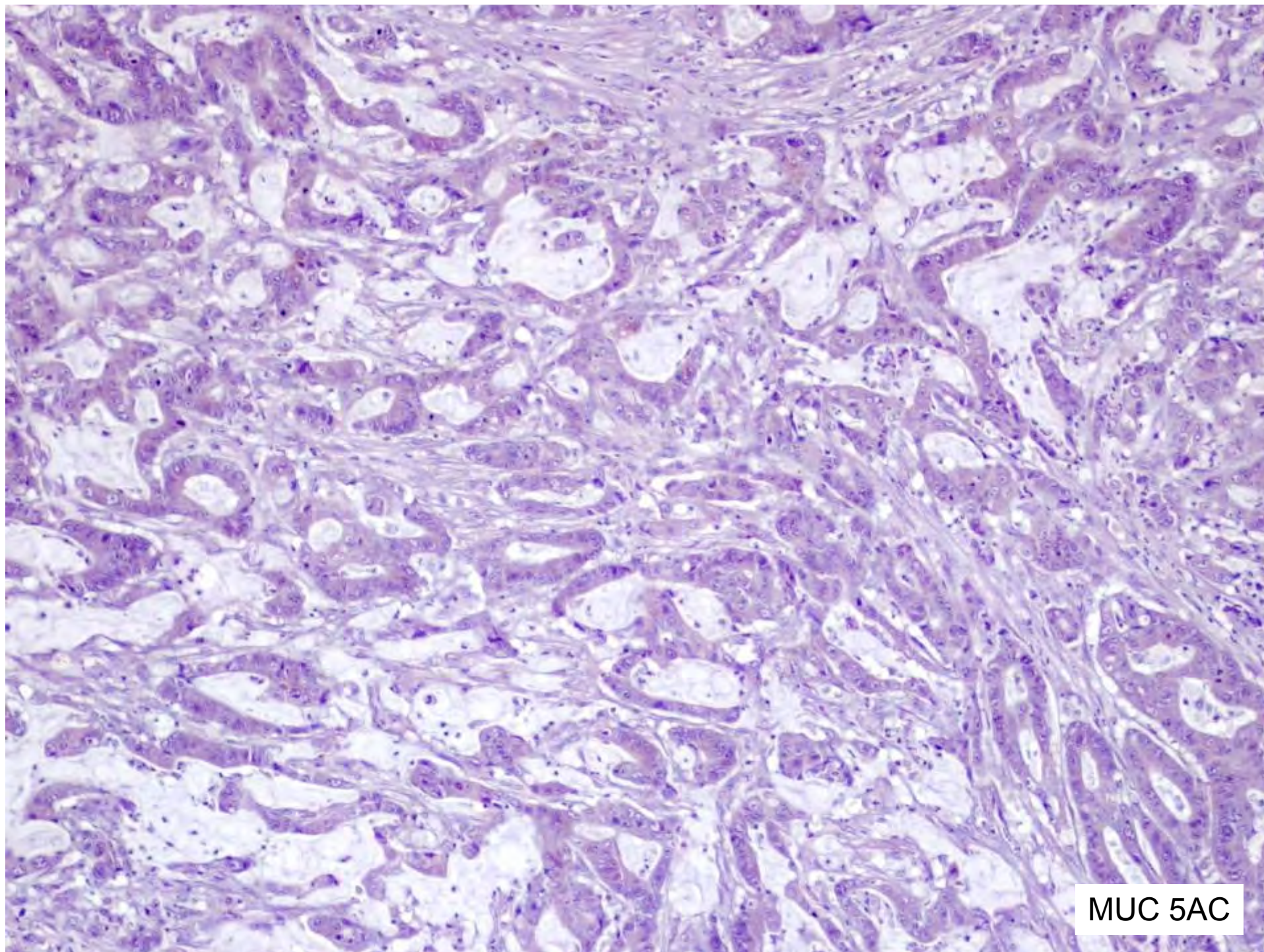

MUC 5AC

Immunohistochemical profile of the adenomatous lesion and invasive neoplasia

CDX2 + (diffuse)

MUC2 + (diffuse)

MUC5AC - (negative)

Tubular adc (WHO), intestinal ca (Laurén), glandular carcinoma with intestinal phenotype (Carneiro)

pTNM: T2N1Mx