

ACADEMIE INTERNATIONALE DE PATHOLOGIE DIVISION FRANÇAISE

Cancers gastriques (sporadic and familial) et états précancéreux

Cas 8

Fátima Carneiro
IPATIMUP & FMUP/HSJ
Porto, Portugal

Case 8 – H06/6932 – Male, 58 y, fungating gastric neoplasia

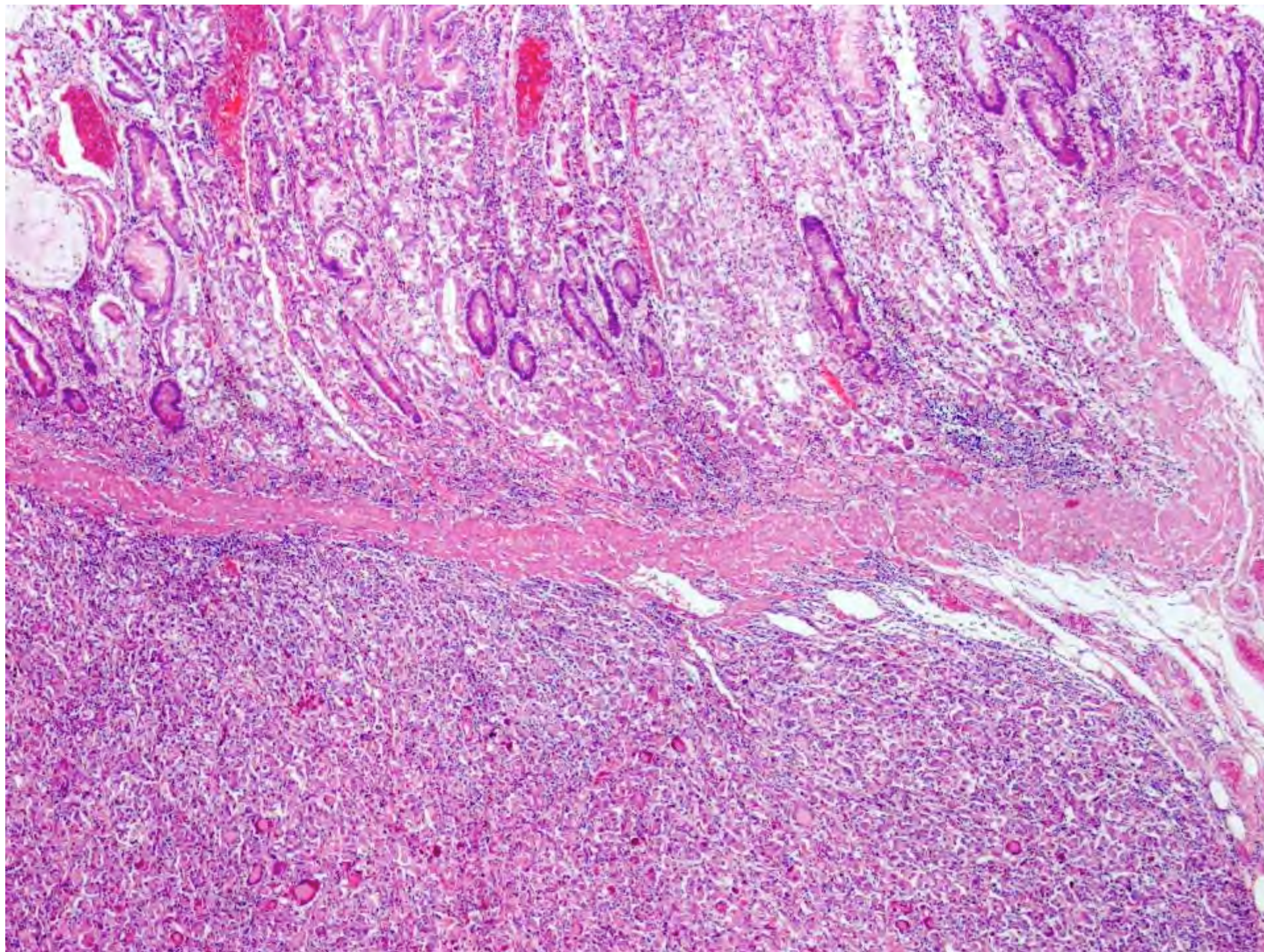

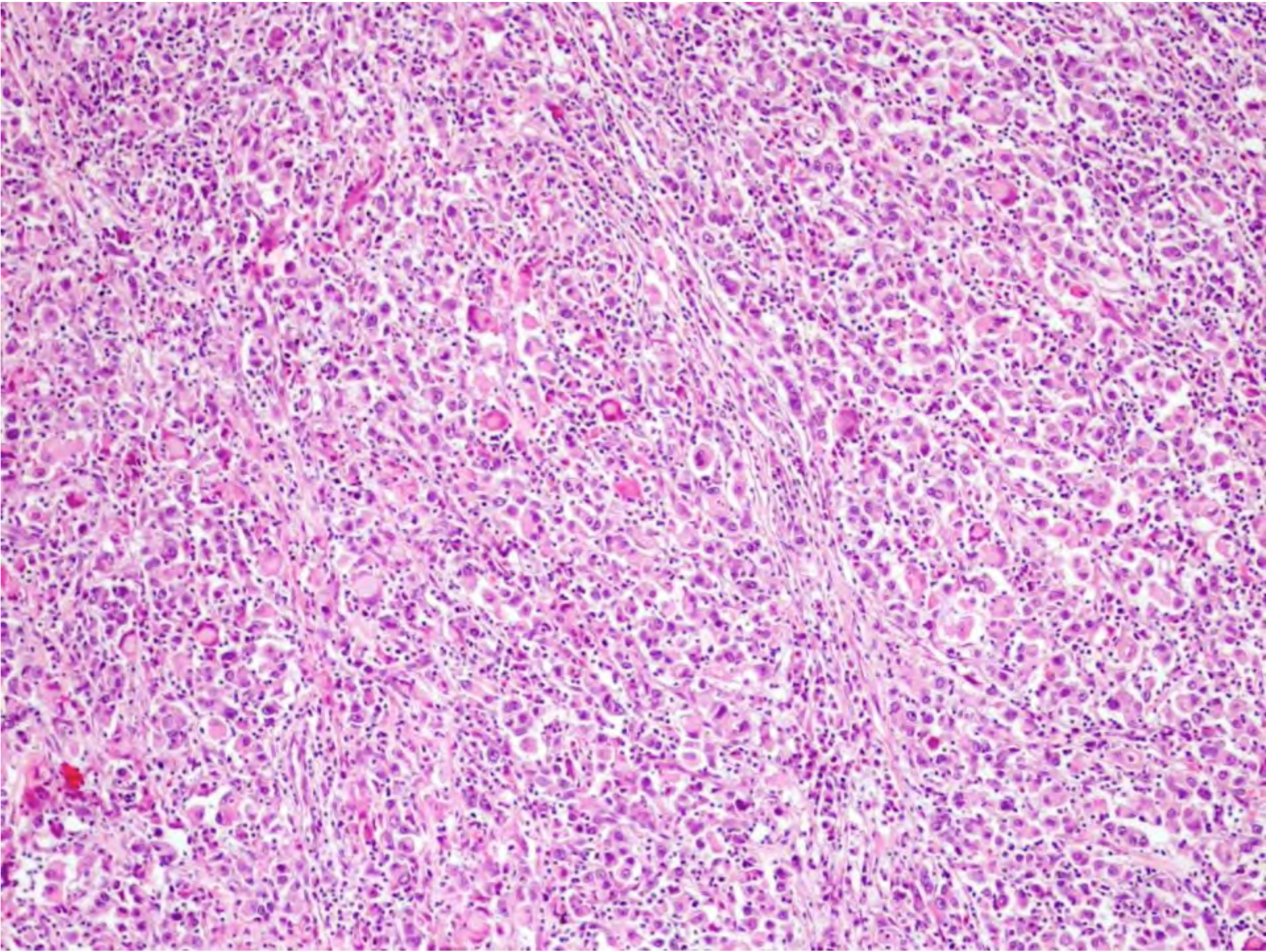

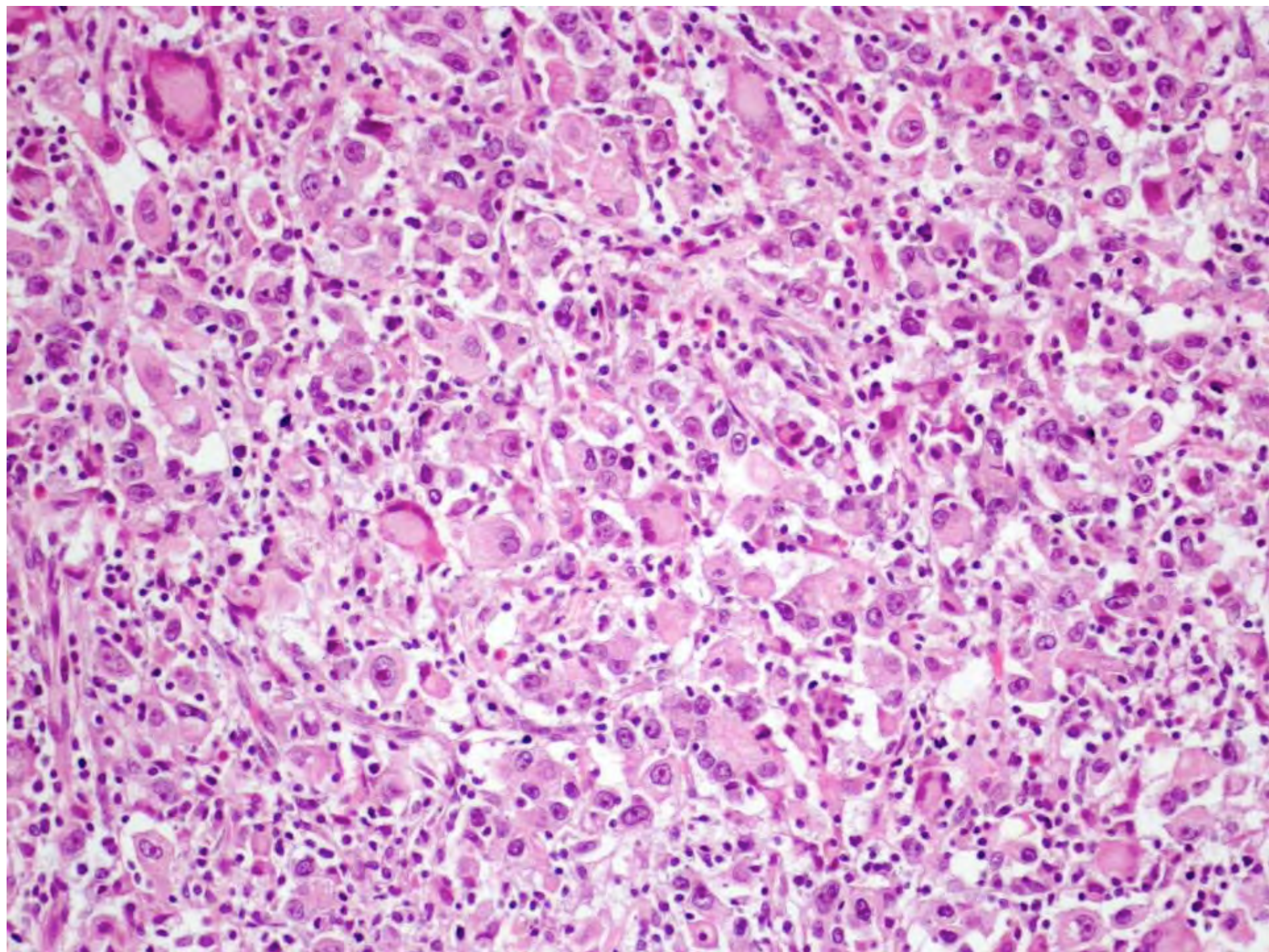

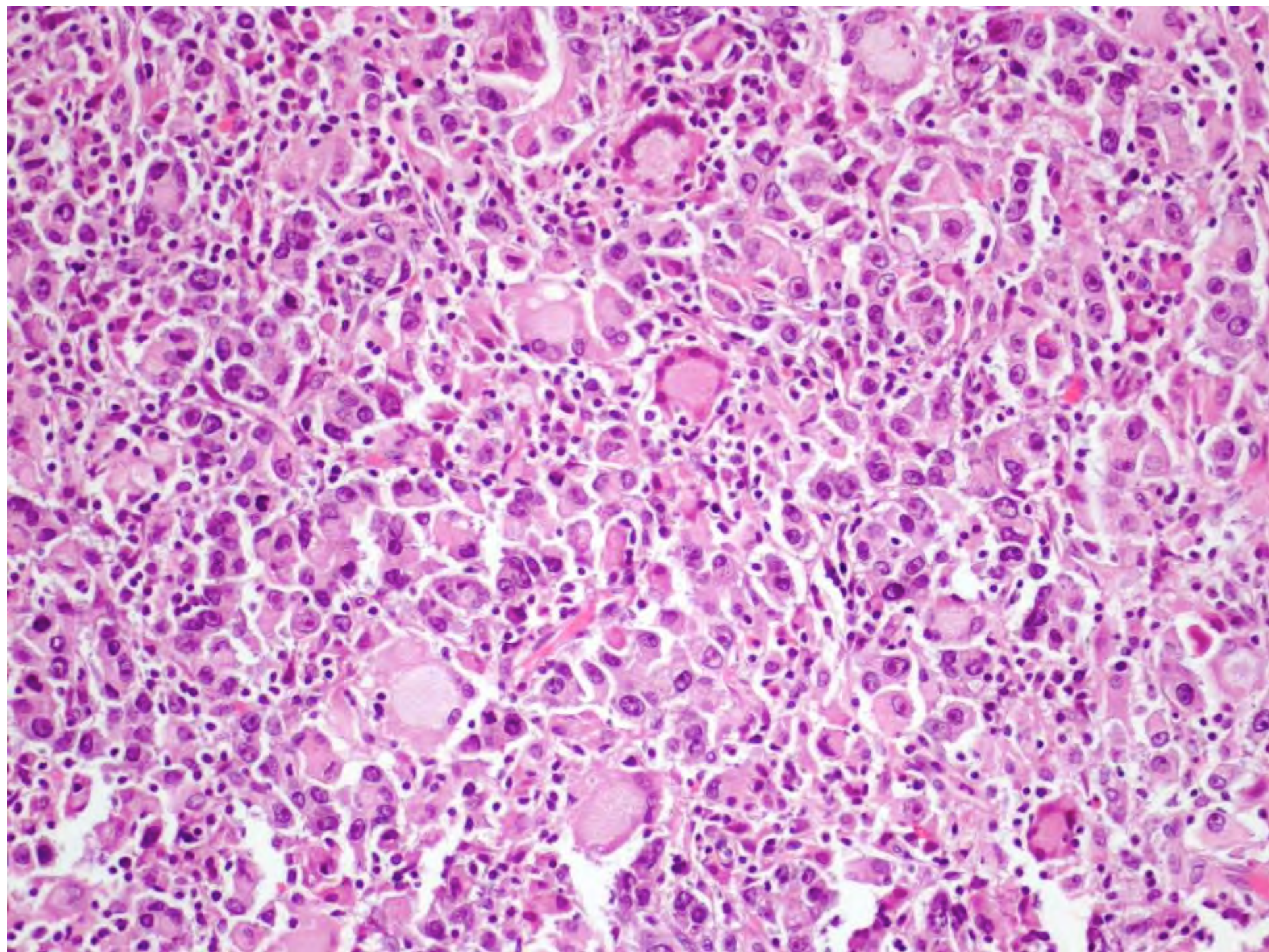

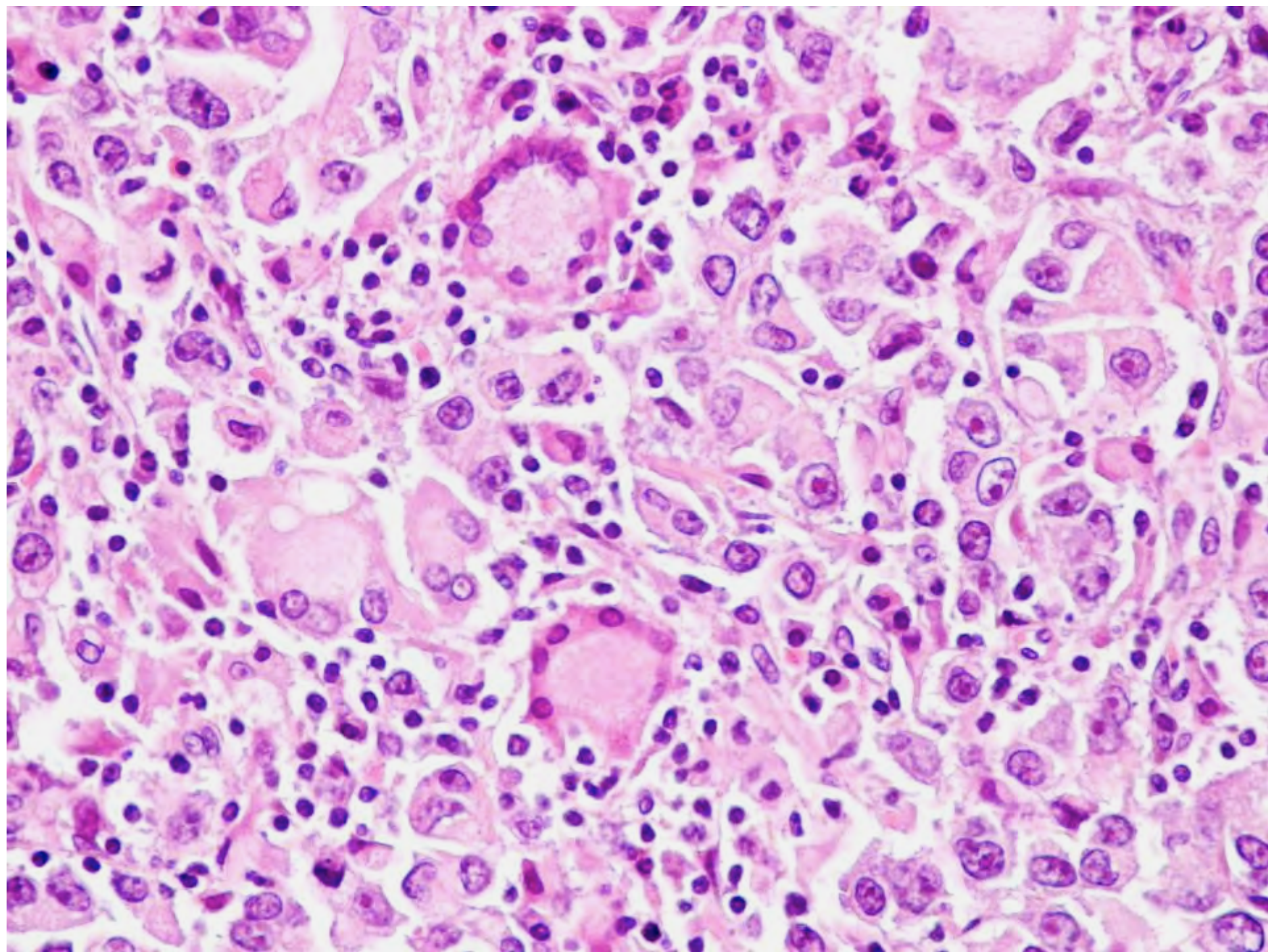

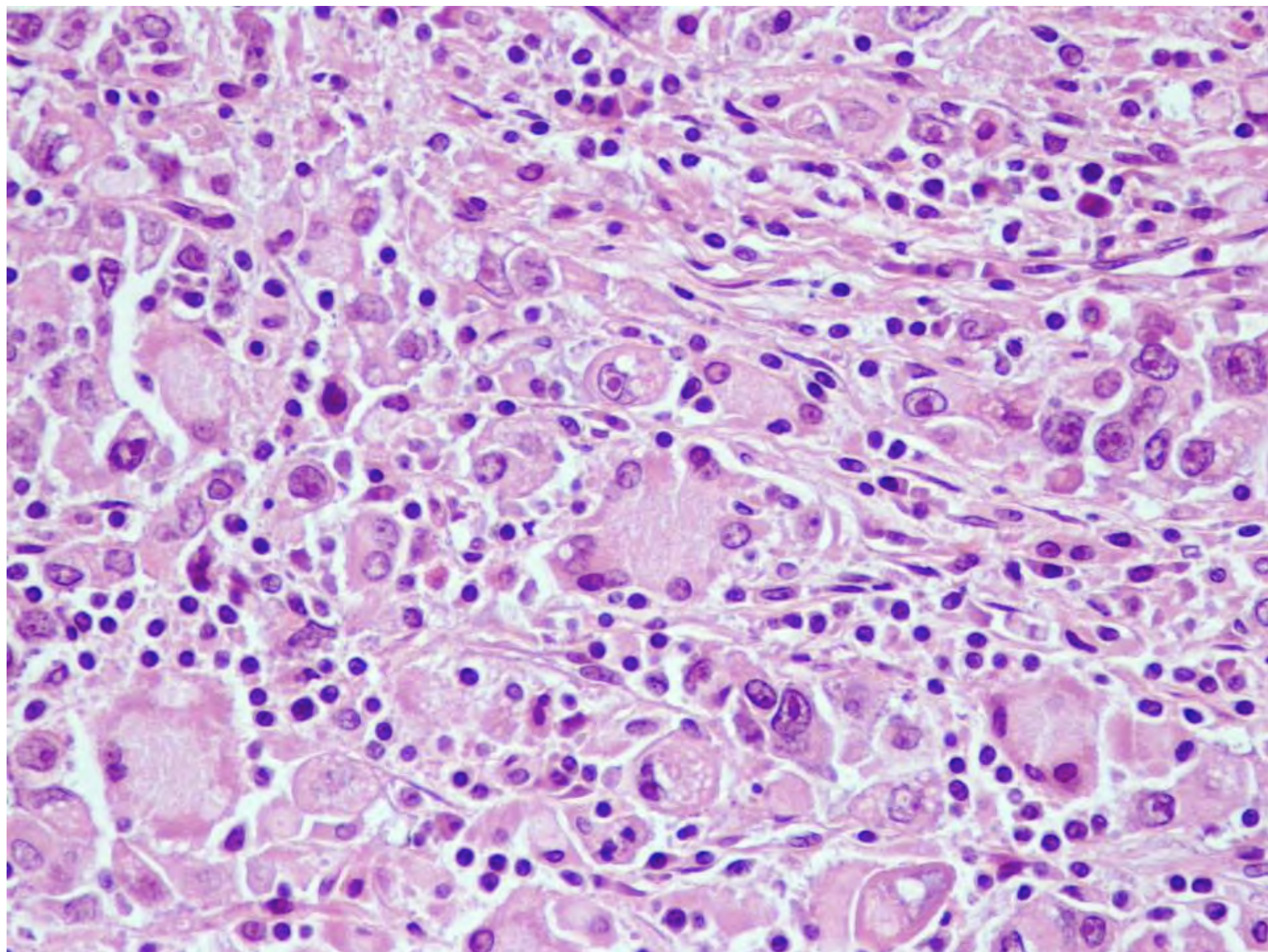

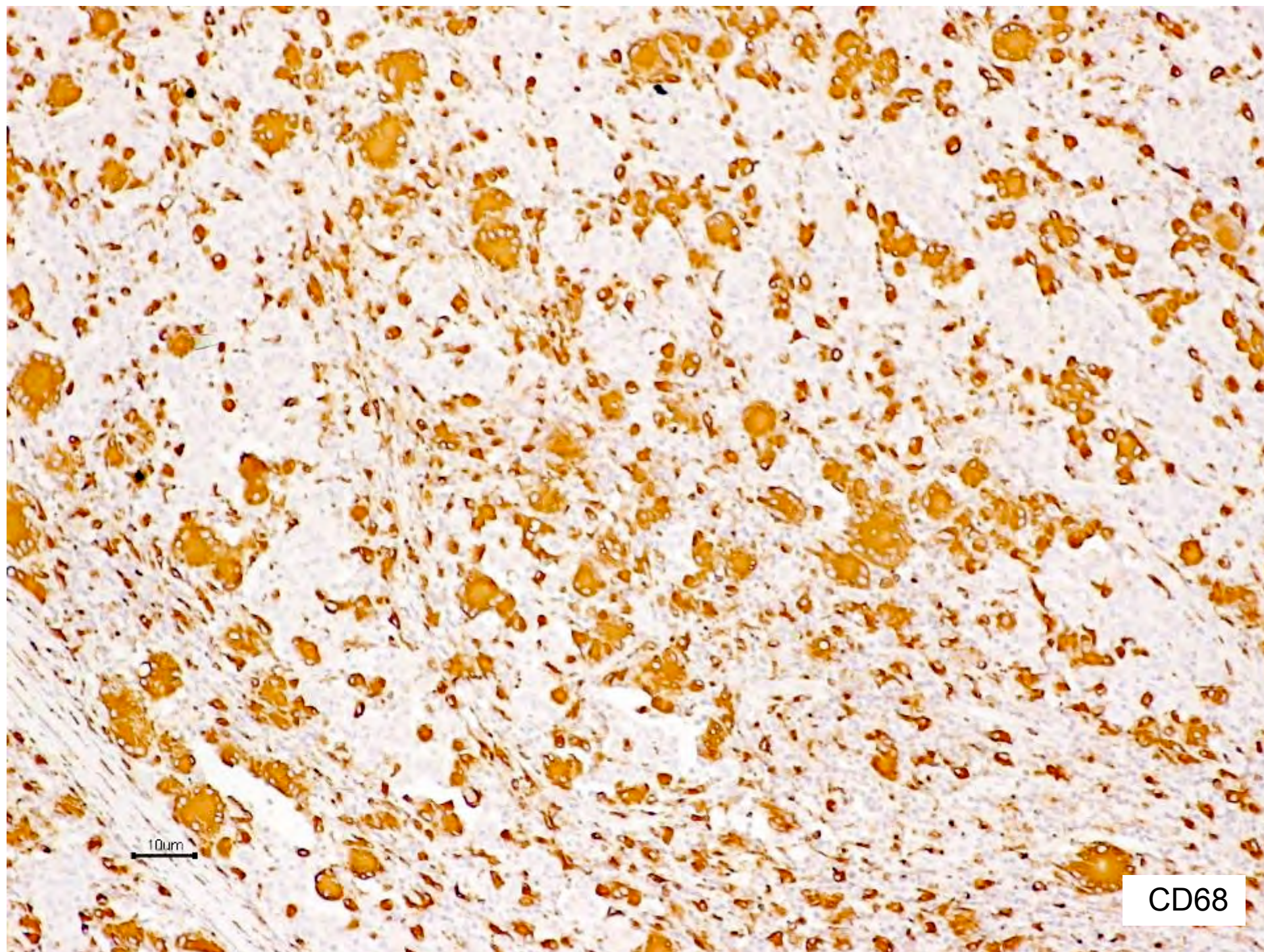

CD68





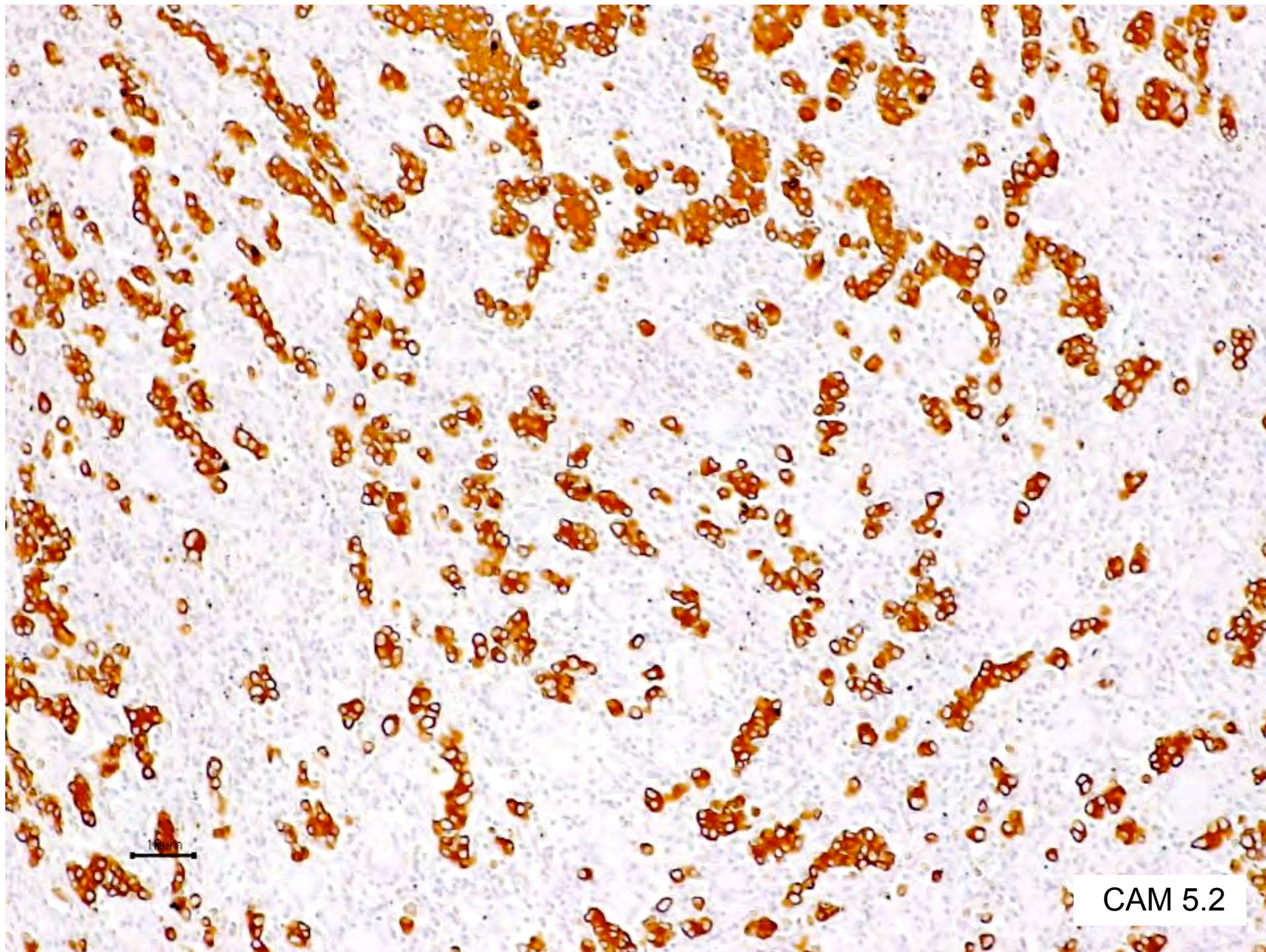

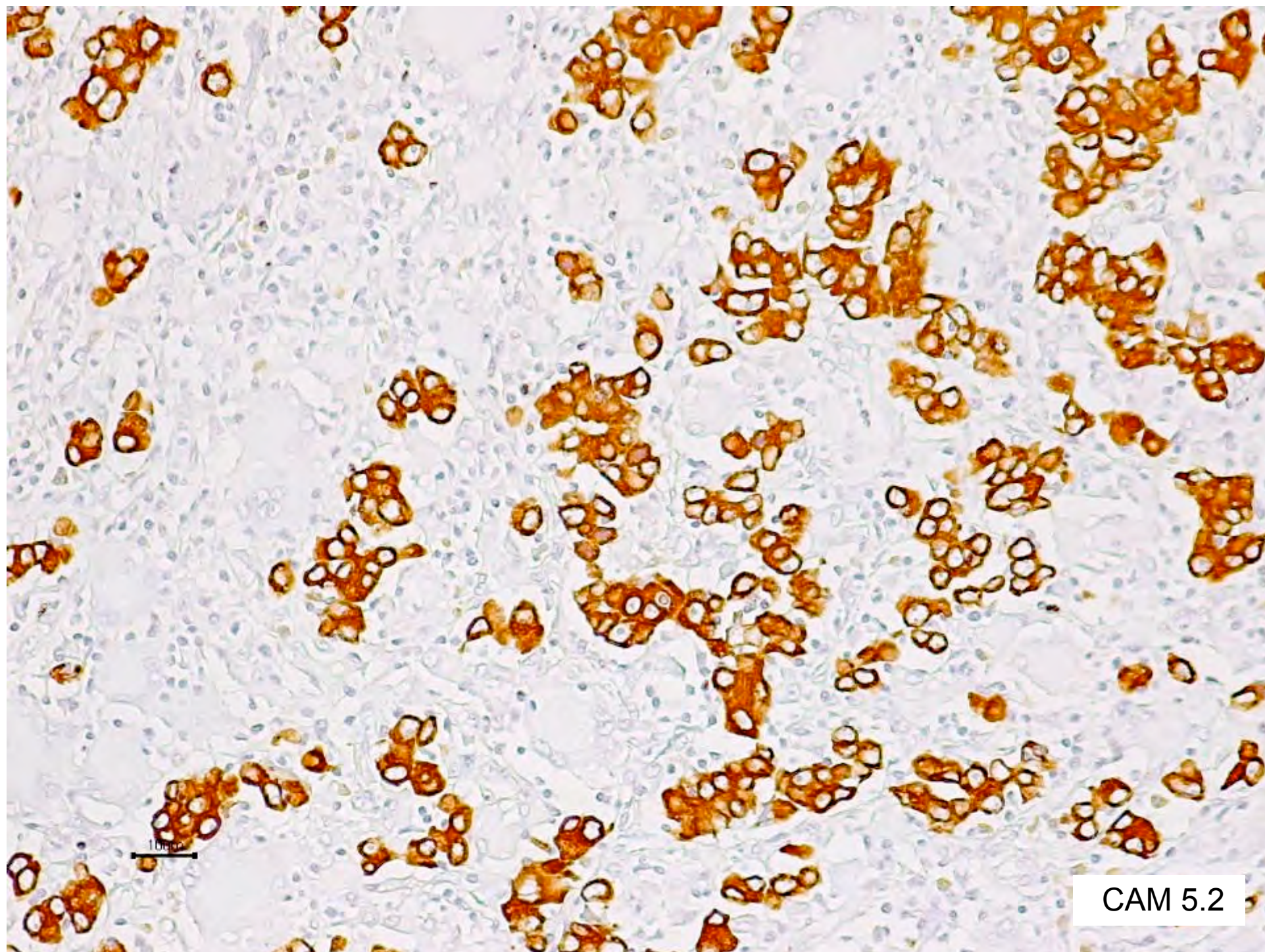

CAM 5.2

Gastric carcinoma with osteoclast-like giant cells

pTNM: T3N1Mx